Journal of Research in Medical and Dental Science 2021, Volume 9, Issue 2, Page No: 140-145

Copyright CC BY-NC 4.0 Available Online at: www.jrmds.in eISSN No. 2347-2367: pISSN No. 2347-2545



Endodontic Periodontal Lesion Diagnosis and Treatment Decision Analysis

Keerthika R, Nivedhitha MS*

Department of Conservative dentistry and Endodontics, Saveetha Dental College and Hospitals, Saveetha Institute of Medical And Technical Sciences, Saveetha University, Chennai, India

ABSTRACT

The relationship between periodontal and endodontic disease has been a controversial aspect for more than a century. Differentiating between these periodontal and endodontic disease is very difficult due their developmental, embryonic, anatomic and functional similarities. Nature pain is often considered as the first clue which should be supported by the radiographic and clinical evaluation for the correct diagnosis of the condition. The aim of this review was to develop a decision tree for easier and accurate diagnosis of periodontal and endodontic disease. A brief pubmed search was performed on endodontic and periodontal lesion using "MESH" terms "endo-perio lesion", "diagnosis of endo perio lesion"," decision making of endo-perio lesion". In addition some websites and local guidelines were screened. By following the correct and appropriate diagnostics methods ,accurate diagnosis of Endodontic -Periodontal disease can be done and the treatment for the particular condition could be achieved. With a decision tree, the diagnosis and pharmacological management of the pulpal and periapical diseases becomes easier for the dentist in regular clinical practice. A decision tree and a flow chart for daily practice which should be started up as soon as the patient presents with pain or swelling due to pulpal or periodontal periapical pathology. In this aspect active management of the infection can be done with sound knowledge on the endodontic periodontal lesions.

Key words: Endoperio lesion, Periodontal, Pulpal, Diagnosis, Treatment plan

HOW TO CITE THIS ARTICLE: Keerthika R, Nivedhitha MS, Endodontic Periodontal Lesion Diagnosis and Treatment Decision Analysis, J Res Med Dent Sci, 2021, 9 (2): 140-145.

Corresponding author: Nivedhitha MS **e-mail**⊠: nivedhitha@saveetha.com

Received: 23/09/2020 Accepted: 02/02/2021

INTRODUCTION

Skin and soft tissue infections (SSTIs) have variable etiology and clinical presentation and is commonly seen in both in ambulatory and hospital The interrelation between the pulp and the periodontium are very difficult to understand and also have been a controversial topic over years which could be owed to their developmental, embryonic, anatomic and functional similarities [1,2]. It was first described by Simring et al. [3]. Differentiating the disease being a pulpal or periodontal origin presents various challenges due to the complexity in the communicating pathways between the pulp and the periodontium [3,4]. The endodontic and periodontal lesion is closely interrelated presenting both the signs of pulpal and periodontal involvement which makes their diagnosis quite complex. The disease can be a result of one or other or even can be from two different unrelated processes which gets related with the advancement of disease. Diagnosing the disease is the most challenging aspect of this disease which requires deeper knowledge and insight into subject [5].

We have numerous highly cited publications on well-designed clinical trials and lab studies [6-21]. This has provided the right platforms for us to pursue the current study. Thus the aim of this review was to develop a decision tree for easier and accurate diagnosis of periodontal and endodontic diseases.

CLASSIFICATION

Based on the primary cause of the disease, Simon et al. has given classification of endodontic-periodontal lesion as [2,5,22,23]

- (i) Primary endodontic lesions,
- (ii) Primary endodontic lesions with secondary periodontal involvement,

- (iii) Primary periodontal lesions,
- (iv) Primary periodontal lesions with secondary endodontic involvement.
- (v) True combined lesions.

In 1999, the world workshop for classification of periodontal diseases gave classification of periodontitis associated with endodontic disease as

- (i) Endodontic-periodontal lesion,
- (ii) Periodontal-endodontic lesion,
- (iii) Combined lesion.

Pathways of communications

Three main pathways which were considered as prime route for endodontic-periodontal lesions are [3-5,22,24],

Apical foramen.

Dentinal tubules.

Lateral and accessory canals.

Etiological factors [3,24,25]

- ✓ Live pathogens-bacteria, fungi, viruses.
- ✓ Nonliving etiological agents -foreign bodies,

cholesterol crystals, Russell bodies, Rushton hyaline bodies.

Contributing factors [3,24,25]

- ✓ Poor endodontic treatment.
- ✓ Coronal leakage.
- ✓ Root resorption.
- ✓ Perforations.
- ✓ Trauma.
- ✓ Developmental malformations [26].
- ✓ Cracked tooth syndrome.

Characteristics of diseases

The characteristics of diseases are mentioned in Table 1 [3,5,24,25].

Diagnosis [5,22,24,27]

Table 2 describes the diagnostic features of endo perio lesion.

Table 3 describes the findings of endo perio lesion [3,24]

Figure 1 shows the decision analysis for diagnosis of endodontic-periodontal lesion.

Figure 2 Shows decision analysis for diagnosis of endodontic-periodontal lesion [22].

Table 1: Characteristics of diseases.

	Pathogenesis	Clinical Features	Treatment	Prognosis	
Primary Endodontic Lesion	It arises as a sequel of pulpitis from dental caries, wear defects, trauma and fracture. A primary endodontic lesion presents a necrotic pulp and a chronic periapical abscess with a sinus tract draining through periodontal ligament space or gingival sulcus.	The lesion presents an 'isolated' periodontal problem in relation to the affected tooth only, without a generalized periodontal disease. H/O pulpitis. A sinus tract, originating from apex, is present in sulcus. Negative pulp vitality test.	Endodontic therapy must be performed in multiple appointment, to reevaluate healing process between the beginning and completion of treatment. Periodontal therapy isn't required usually.	They exhibit good prognosis. Radiographic and clinical healing occurs rapidly. A sinus tract heals soon after canal debridement -within 3-6 months.	
Primary Periodontal Lesion	The lesion develops as sequelae of progressing periodontal problem extending to the apex. Plaque represents the prime etiologic factor.	Patients present with generalized chronic periodontitis. Minimal or no pain. Positive pulp vitality test.	Surgical/ non-surgical periodontal therapy. Re- evaluation must be done periodically to check for retro- infection of pulp	The prognosis is entirely dependent on periodontal therapy and hence, extent of periodontal damage.	
Primary Endodontic Lesion with Secondary Periodontal Involvement	It arises when periodontal problem develops on teeth with PEL. Plaque and calculus is often deposited in draining sinus tract; creating a secondary periodontal problem	Negative pulp vitality test. Presence of plaque and calculus, in the way of sinus tract.	Endodontic therapy. Periodontal therapy – should not be employed until complete debridement of canal is achieved	Prognosis of endodontic therapy is predictable. Regeneration of periodontal tissue depends upon the extent of tissue destruction	
Primary Periodontal Lesion with Secondary Endodontic Involvement	It arises as retro-infection of pulp, when periodontal lesion extends to apex. It may also follow the path through a lateral canal.	Negative/ altered pulp vitality test (as pulp can be necrotic/ partially vital, especially in multi-rooted teeth)	Surgical/ non-surgical periodontal therapyEndodontic therapy	The prognosis depends upon periodontal therapy and hence, extent of periodontal damage.	
True Combined Lesion	Here pulpal and periodontal lesions develop and unite independently.	Features are similar to primary periodontal lesions. In addition, there must be some caries, trauma, fracture, wear defects, deep restoration or history of endodontic therapy. Negative pulp vitality test.	Endodontic therapy and periodontal therapy. Root resection can be in need with regenerative therapy.	Prognosis of lesion is related to extent of periodontal damage.	

Table 2: Diagnosis.							
Clinical	Pulpal	Periodontal					
Vitality	Non vital	Vital Not related Primary cause chronic					
Restorative	Deep or extensive						
Plaque/calculus	Not related						
Inflammation	acute						
Pockets	Single, narrow	Multiple, wide coronally					
pH value	Often acid	Usually alkaline					
Trauma	Primary or secondary	Contributing factor					
Microbial	few	complex					
Radiographic							
Pattern	localized	generalised					
Bone Loss	Wider apically	Wider coronally					
Periapical	radiolucent	Not often related					
Vertical bone loss	no	yes					
Histopathological							
Junctional epithelium	No apical migration	Apical migration					
Granulation tissue	apical	coronal					
Gingival	normal	recession					
Treatment	Root canal therapy	Periodontal treatment					

Table 3: Findings of endo perio lesion.

Examination/ tests	Primary Endodontic lesion	Primary periodontal lesion	Primary endodontic secondary periodontal	Primary periodontal secondary endodontic	True combined lesion or concomitant lesion
Visual	Presence of sinus opening. Presence of decay/large restoration, fractured restoration or tooth/erosions/ abrasions/cracks/ discolorations/ poor RCT	Inflamed gingiva/ gingival recession, Accumulation of plaque and subgingival calculus around multiple teeth. Intact teeth Presence of periodontal abscess	Plaque forms at the gingival margin of the sinus tract and leads to inflammation of marginal gingiva exudate Root perforation / fracture/ displaced post	Presence of plaque, subgingival calculus and swelling around multiple teeth Presence of pus, Exudate. Presence of localized/ generalized gingival recession and exposure of root	Plaque, calculus and periodontitis will be present in varying degrees. Swelling around single or multiple teeth Presence of pus, exudate
Pain	Sharp	Usually dull ache Sharp only in acute condition	Usually sharp shooting. Dull ache in chronic conditions	Usually sharp shooting. Dull ache in chronic conditions	Dull ache usually Only in acute conditions it is severe
Palpation	It does not indicate the origin	Pain on palpation	Pain on palpation	Pain on palpation	Pain on palpation
Percussion	Tender on percussion	Tender on percussion	Tender on percussion	Tender on percussion	Tender on percussion
Mobility	Fractured roots and recently traumatized teeth often present high mobility	Localized to generalized mobility of teeth	Localized mobility	Generalized mobility	Generalized mobility with higher grade of mobility related to the involved tooth
Pulp vitality using cold test, electric pulp test	A lingering response-irreversible pulpitis. No response in necrotic pulp	The pulp is vital and responsive to testing	Pulp vitality tests negative	Pulp vitality may be positive in multirooted teeth	Usually negative. Positive response in multirooted teeth
Pocket probing	None unless sinus tract	Moderate	Evident or sinus tract	Severe	Severe, connects with periapex
Sinus tracing	A radiograph with gutta percha points to apex or furcation area in molars	Sinus tract mainly at the lateral aspect of the root	Sinus tract mainly at the apex or furcation area	Sinus tract mainly at the lateral aspect of the root	Difficult to trace out the origin of the lesion
Radiographs	Possible periapical radiolucency	Decreased crestal bone height	Radiolucency from apex to sulcus,decreased crestal bone height	Bone loss approaching apex	Bone loss extending to apex
Cracked tooth	Painful response to chewing	No symptoms	Painful response to chewing	No symptoms	Painful response to chewing

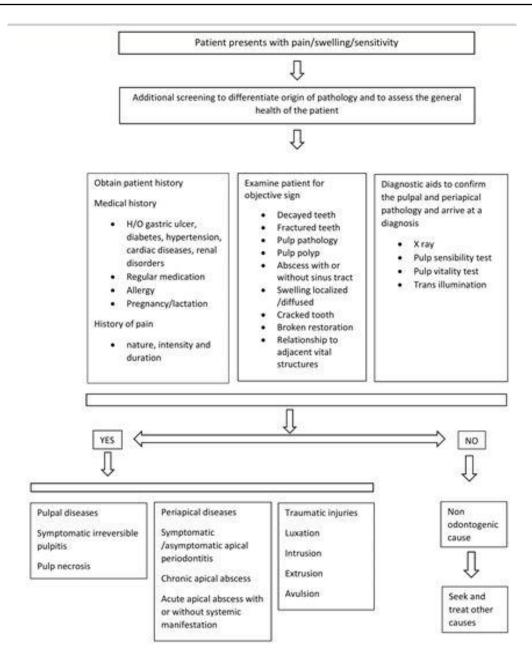

Figure 1: Decision analysis for diagnosis of endodontic-periodontal lesion.

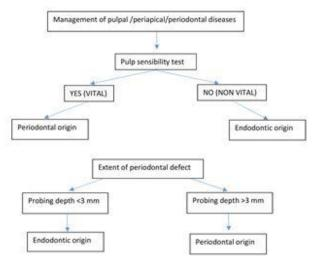

Figure 2: Decision analysis for diagnosis of endodontic-periodontal lesion.

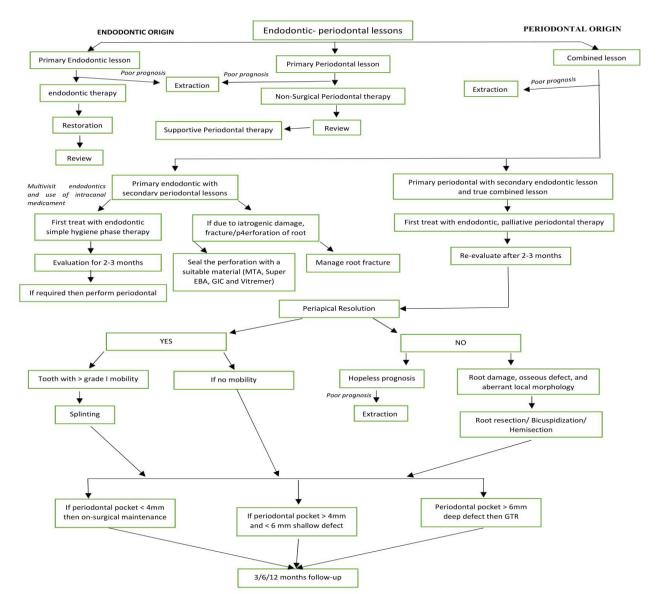

Figure 3: Decision analysis for the treatment of endodontic and periodontal lesion.

Decision analysis for the treatment of endodontic and periodontal lesion (Figure 3) [24,28-31].

ACKNOWLEDGEMENT

The authors would like to acknowledge all the faculties of the Department of Conservative Dentistry and Endodontics for their constant encouragement with my work during all stages.

CONFLICT OF INTEREST

There is no conflict of interest.

REFERENCES

1. Al-Fouzan KS. A new classification of endodontic-periodontal lesions. Int J Dent 2014; 2014.

- Simon JH, Glick DH, Frank AL. The relationship of endodontic-periodontic lesions. J Endodont 2013; 39:41-46.
- Raja Sunitha V, Emmadi P, Namasivayam A, et al. The periodontal-endodontic continuum: A review. J Conservative Dent 2008; 11:54.
- Zehnder M, Gold SI, Hasselgren G. Pathologic interactions in pulpal and periodontal tissues. J Clin Periodontol 2002; 29:663-671.
- 5. Shenoy N, Shenoy A. Endo-perio lesions: Diagnosis and clinical considerations. Indian J Dent Res 2010; 21:579.
- Govindaraju L, Neelakantan P, Gutmann JL. Effect of root canal irrigating solutions on the compressive strength of tricalcium silicate cements. Clin Oral Investigations 2017; 21:567-571.
- 7. Azeem RA, Sureshbabu NM. Clinical performance of direct versus indirect composite restorations in

- posterior teeth: A systematic review. J Conservative Dent 2018; 21:2.
- 8. Jenarthanan S, Subbarao C. Comparative evaluation of the efficacy of diclofenac sodium administered using different delivery routes in the management of endodontic pain: A randomized controlled clinical trial. J Conservative Dent 2018; 21:297.
- 9. Manohar MP, Sharma S. A survey of the knowledge, attitude, and awareness about the principal choice of intracanal medicaments among the general dental practitioners and nonendodontic specialists. Indian J Dent Res 2018; 29:716-720.
- 10. Mahalakshmi Nandakumar IN. Comparative evaluation of grape seed and cranberry extracts in preventing enamel erosion: An optical emission spectrometric analysis. J Conservative Dent 2018; 21:516.
- 11. Teja KV, Ramesh S, Priya V. Regulation of matrix metalloproteinase-3 gene expression in inflammation: A molecular study. J Conservative Dent 2018; 21:592.
- 12. Janani K, Sandhya R. A survey on skills for cone beam computed tomography interpretation among endodontists for endodontic treatment procedure. Indian J Dent Res 2019; 30:834-838.
- 13. Khandelwal A, Palanivelu A. Correlation between dental caries and salivary albumin in adult population in Chennai: An in vivo study. Br Dent Sci 2019; 22:228-233.
- 14. Malli Sureshbabu N, Selvarasu K, Nandakumar M, et al. Concentrated growth factors as an ingenious biomaterial in regeneration of bony defects after periapical surgery: A report of two cases. Case Reports Dent 2019; 2019.
- 15. Poorni S, Srinivasan MR, Nivedhitha MS. Probiotic Streptococcus strains in caries prevention: A systematic review. J Conservative Dent 2019; 22:123.
- 16. Rajakeerthi R, Nivedhitha MS. Natural product as the storage medium for an avulsed tooth–A systematic review. Cumhuriyet Dent J 2019; 22:249-256.
- 17. Rajendran R, Kunjusankaran RN, Sandhya R, et al. Comparative evaluation of remineralizing potential of a paste containing bioactive glass and a topical cream containing casein phosphopeptide-amorphous calcium phosphate: An in vitro study. Pesquisa Br Odont Clin Integr 2019; 19.
- 18. Ramarao S, Sathyanarayanan U. CRA Grid-A preliminary development and calibration of a paper-based objectivization of caries risk assessment in undergraduate dental education. J Conservative Dent 2019; 22:185.

- 19. Siddique R, Nivedhitha MS. Effectiveness of rotary and reciprocating systems on microbial reduction: A systematic review. J Conservative Dent 2019; 22:114.
- 20. Siddique R, Sureshbabu NM, Somasundaram J, et al. Qualitative and quantitative analysis of precipitate formation following interaction of chlorhexidine with sodium hypochlorite, neem, and tulsi. J Conservative Dent 2019; 22:40-47.
- 21. Siddique R, Nivedhitha MS, Jacob B. Quantitative analysis for detection of toxic elements in various irrigants, their combination (precipitate), and para-chloroaniline: An inductively coupled plasma mass spectrometry study. J Conservative Dent 2019; 22:344.
- Rotstein I, Simon JH. Diagnosis, prognosis and decisionmaking in the treatment of combined periodontalendodontic lesions. Periodontology 2004; 34:165-203.
- 23. Goiriz B, Diaz E, Estevez R, et al. Management in the diagnosis and treatment of Endo-Perio lesions. J Clin Exp Dent 2017; S15–15.
- 24. Parolia A, Gait TC, Porto IC, et al. Endo-perio lesion: A dilemma from 19 th until 21 st century. J Interdisciplinary Dent 2013; 3:2.
- 25. Parolia A, Gait TC, Porto IC, et al. Endo-perio lesion: A dilemma from 19 th until 21 st century. J Interdisciplinary Dent 2013; 3:2.
- 26. Satpathy A, Mohanty G, Datta P, et al. Palatogingival groove and the perio-endo lesion: Management through endo--perio regenerative (IPRF) approach: A case report. Indian J Public Health Res Develop 2019; 10.
- 27. Berman LH, Hargreaves KM, Cohen SR. Cohen's pathways of the pulp expert consult-E-Book. Elsevier Health Sciences 2010.
- 28. Kuka Gİ, Barut G, Gürsoy H. Classification and current treatment options of endo-perio lesions. Yeditepe Dent J 2017; 45–48.
- 29. Schmidt JC, Walter C, Amato M, et al. Treatment of periodontal-endodontic lesions—a systematic review. J Clin Periodont 2014; 41:779-790.
- 30. Vishwanath V, Rao HM, Prasad BK, et al. Successful endodontic management of endo-perio lesions with different treatment modalities: Case series. J Res Dent Sci 2019; 10:105.
- 31. Solomon C, Chalfin H, Kellert M, et al. The endodonticperiodontal lesion: a rational approach to treatment. J Am Dent Assoc 1995; 126:473-479.